What is the best diagnosis?

- A. Nevvoid malignant melanoma
- B. Cellular blue nevus
- C. Bednar tumor
- D. Pigmented sarcomatoid basal cell carcinoma
- E. Desmoplastic melanoma

Bednar Tumor (Pigmented Dermatofibrosarcoma Protuberans)



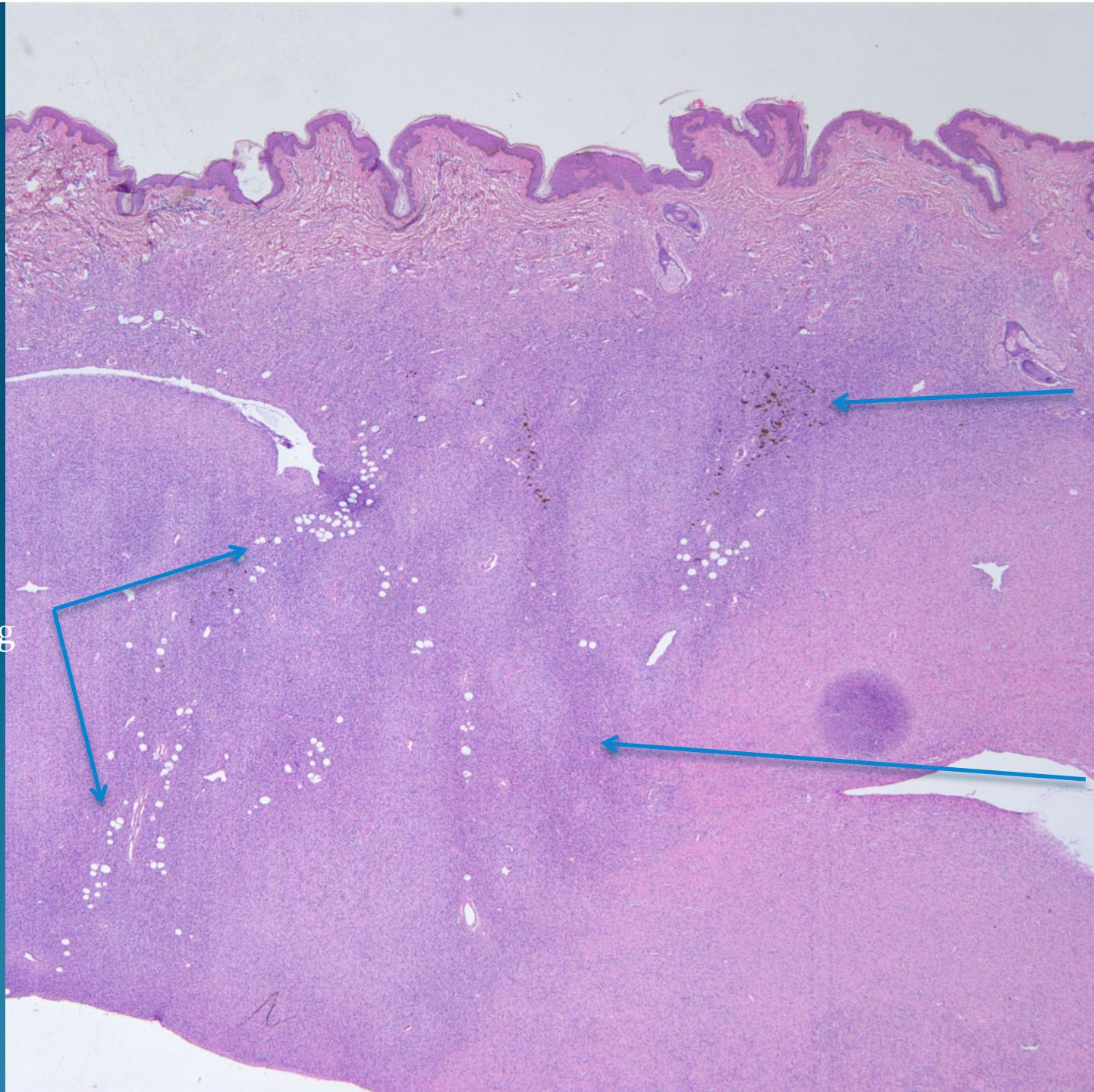

Cellular
Tumor
Entrapping
fat

Melanin
Pigmented
Spindle
cells

Storiform
Pattern
of spindle
cells